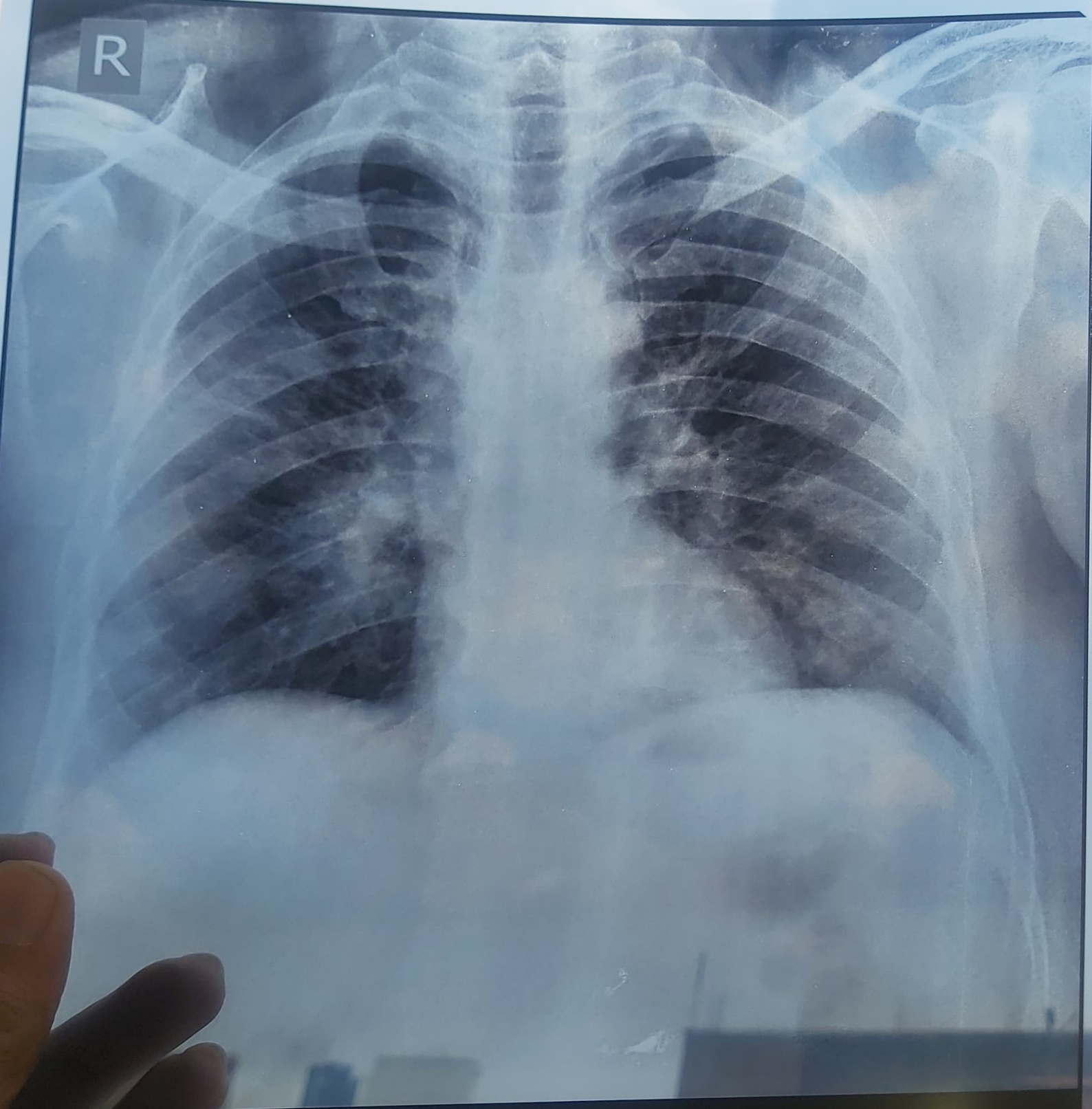




ALAMGIR

58YRS

Male

53879

61.6 %

est

Chest PA

30/04/2021

DR. I K SINHA MBBS

ARIBAG PATHOLOGY (MAHAVIR X-RAY) NAWAB GANJ, NEAR TOWN HALL